Pathology Request



Patient:John SmithAttending Physician:William Fambord M.D.Patient ID:MRN-12345Referring Physician:Michael Trupnick

Patient DOB:09/22/1949 (60)Visit ID:23142Patient Gender:maleDepartment:EndoscopyExam Date:03/29/2010Exam Performed:Colonoscopy

Indications:

• Recent bleeding (459.0).

• Pain centered in the left lower quadrant of the abdomen (789.04).

Summary:

• Moderately severe diverticulosis (562.10) found in the sigmoid colon.

• A single large sessile polyp was found in the ileocecal valve (211.3); removed by hot biopsy polypectomy. Chromoscopy procedure performed.

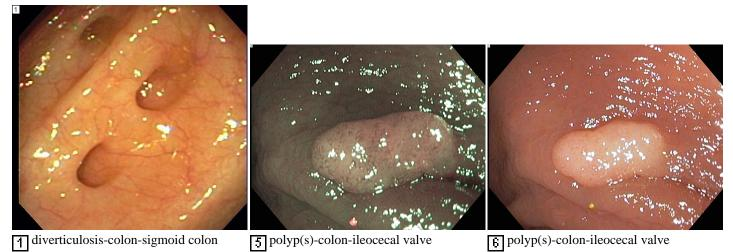

Specimens Submitted:

Jar	Method	Location	Distance
1	biopsy	Ileocecal Valve	Polyp

Signature:	
William Fambord M.D.	Date